

Splinting maxillary teeth from labial when there are very large embrasure spaces.



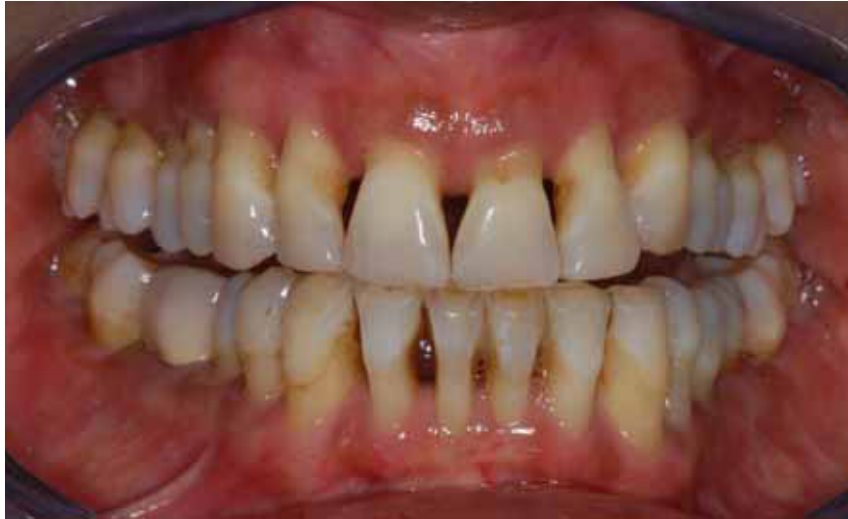

Pre-op



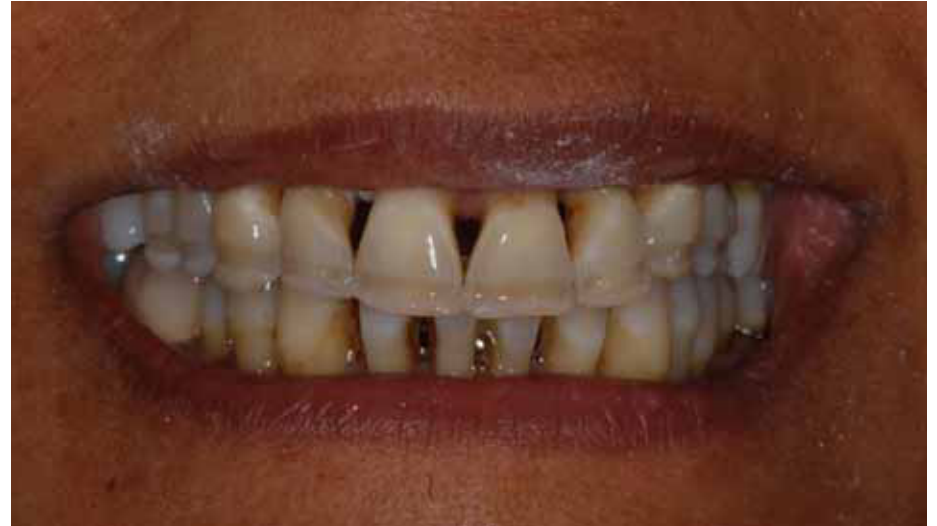

Splint prep into enamel



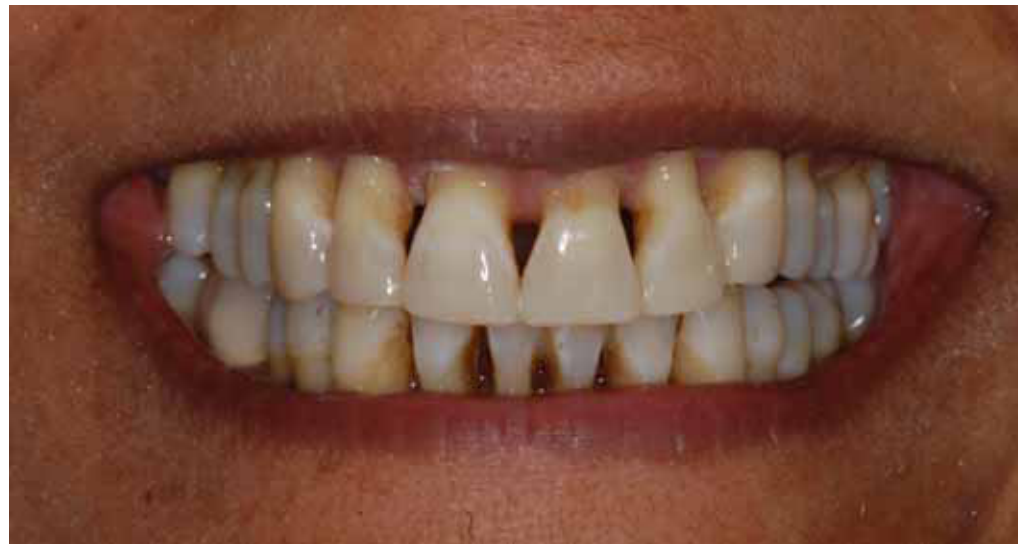

Final after bonding over the Ribbond.

*Photos and case by
Jeff Everitt DMD*

everittandmaisel.com